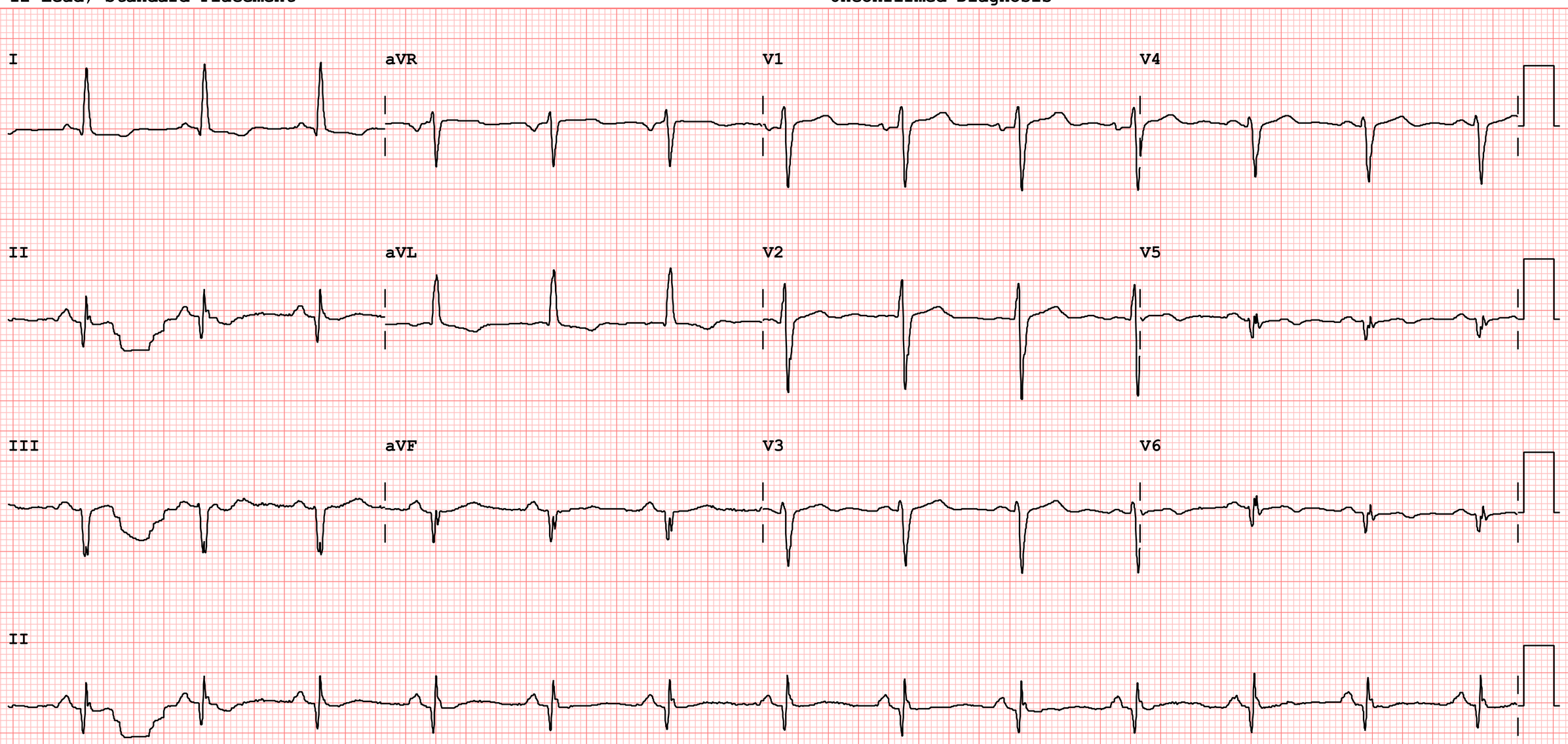
MUTHYALA RAMESH 09/11/2021 11:54:41

52 Years Male SRINIVASA HEART CENTRE,HNK,WGL.

Rate	78	. SINUS RHYTHM	normal P axis, V-rate 50- 99
RR	769	. LAD, CONSIDER LAFB OR INFERIOR INFARCT	axis(240,-30), Q&R II III aVF
PR	142	. CONSIDER ANTEROLATERAL INFARCT	Q >30mS, I aVL V3-V6,I,aVL
QRSD	100	. ABNORMAL T, CONSIDER ISCHEMIA, LATERAL LEADS	T <-0.20mV, I aVL V5 V6
QT	383		
QTcB	437		
QTcF	418		
--AXIS--			
P	69		
QRS	-30		
T	119		

- ABNORMAL ECG -

12 Lead; Standard Placement Unconfirmed Diagnosis



Device: Speed: 25 mm/sec Limb: 10 mm/mV Chest: 10.0 mm/mV F 60~ 0.15-150 Hz 100B CL P?